#### Neuroendocrinology Letters Volume 40 No. 7-8 2020 ISSN: 0172-780X; ISSN-L: 0172-780X; Electronic/Online ISSN: 2354-4716 Web of Knowledge / Web of Science: Neuroendocrinol Lett Pub Med / Medline: Neuro Endocrinol Lett

## Normal height and novel mutations in growth hormone deficiency adults with pituitary stalk interruption syndrome

# Cheng-Zhi WANG<sup>1,2</sup>, Qian WEI<sup>1</sup>, Ling-Ling GUO<sup>1,3</sup>, Hong-Yan LIU<sup>1</sup>, Qing-Hua GUO<sup>1,4 #</sup>, Yi-Ming MU<sup>1 #</sup>

- 1 Department of Endocrinology, The First Medical Center of PLA General Hospital, Beijing, 100853, China.
- 2 Department of Endocrinology, Sun Yat-Sen Memorial Hospital, Sun Yat-Sen University, Guangzhou, 510120, China.
- <sup>3</sup> Department of Endocrinology, Beijing electric teaching hospital of Capital Medical University, Beijing, 100073, China.
- 4 Department of Endocrinology, Hainan Branch of Chinese PLA General Hospital, Sanya, Hainan, 572000, China.

Correspondence to:	Qing-Hua Guo, MD
	Department of Endocrinology, The First Medical Center of PLA General Hospital,
	100853, Beijing, China
	тец.: +86 10 55499102; ғах: +86 10 68168631; е-ман.: gqh301@sina.com
	Yi-Ming Mu, MD & Ph.D
	Department of Endocrinology, The First Medical Center of PLA General Hospital,
	100853, Beijing, China
	тец.: +86 10 66936213; FAX: +86 10 68168631; E-MAIL: muviming@301hospital.com.cn

Submitted: 2019-08-15 Accepted: 2019-11-12 Published online: 2019-12-20

*Key words:* Pituitary stalk interruption syndrome; Hypopituitarism; Short stature

Neuroendocrinol Lett 2019; 40(7-8):299–304 PMID: 32304364 NEL407819C02 © 2019 Neuroendocrinology Letters • www.nel.edu

AbstractOBJECTIVE: Pituitary stalk interruption syndrome (PSIS) is a rare congenital<br/>disease which results in hypopituitarism. Patients with PSIS often exhibit short<br/>stature due to their deficiency of growth hormone (GH).<br/>CASE PRESENTATION: Here, we present two rare cases of adults males with PSIS,<br/>in which the patients were of normal height and did not take any GH supple-<br/>ments. Sterility and multiple hormone deficiencies including GH were seen in

ments. Sterility and multiple hormone deficiencies including GH were seen in both of them. Through whole exome sequencing of their DNA, we found novel mutations they shared, three in *MUC4* (c.7815G>T, c.3548C>T, c.3399C>G) and one in *NBPF10* (c.536C>A).

**CONCLUSION:** The present cases suggest that there are exceptions in GH deficient patients where a select few can attain normal heights without GH therapy. Genetic screening can be a predictor for prognoses of rare types of hypopituitarism.

#### Abbreviations:

PSIS - pituitary stalk interruption syndrome TSI   IHH - isolated hypogonadotropic hypogonadism Gn   SDS - standard deviation scores IGF   GH - growth hormone n.v   ACTH - adrenal corticotropic hormone MF   F - cortisol	nRH - gonadotropin-releasing hormone F1 - insulin-like growth factor 1 v normal value
---	---

## BACKGROUND

Pituitary stalk interruption syndrome (PSIS) is a rare congenital disorder that manifests with varying degrees of anterior pituitary hormone deficiency (Fernandez-Rodriguez et al. 2011; Bar et al. 2015; Yang et al. 2013). A thin pituitary gland together with ectopic neurohypophysis and an interrupted stalk on MRI are typical features of PSIS (Fujisawa et al. 1987; Fujisawa et al. 1987). As diagnosis of the disease is based on MRI, many cases were initially diagnosed as growth hormone deficiency (GHD), isolated hypogonadotropic hypogonadism (IHH) or other types of hypopituitarism for the related hormones could not be transported from hypothalamus to pituitary. Among all the hormone deficiencies, GH deficiency is present most frequently in the majority of patients (Fernandez-Rodriguez et al. 2011; Wang et al. 2015; Kikuchi et al. 1988).

For most PSIS patients with GH deficiency, they have to receive GH therapy from childhood in order to achieve a decent height at adult age, or they may stay short stature till adulthood. In our center, there were some patients who refused GH therapy for economic reasons since currently life insurance covers little for rare diseases. After follow-up for these patients, we found something interesting that the untreated patients had achieved height gain without exogenous GH. Two males (unrelated) had reached a normal height in their adulthood.

We further sequenced their DNA and analyzed mutants found in them. Here we report several novo mutations these sporadic cases shared. One in *NBPF10* gene, three in *MUC4* gene.

## **CASE PRESENTATION**

#### <u>Case 1</u>

A 32-year-old male was admitted to department of endocrinology for growth retardation. Born in a difficult labor with breech delivery, he denied a family history and consanguineous parents. His father was 163 cm, his mother 164 cm. His growth had always been retarded. He was diagnosed with a GH deficiency at the age of 8, after which he took euthyrox for nearly two years. At the age of 10, he stopped taking euthyrox and started to take traditional Chinese medicine instead. During this period his height increased very slowly every year (less than 2 cm/y) and he was only 150 cm tall at age 25. He grew 30cm from age 25 to 28, and had never received any exogenous GH. He is currently married without children. During his hospital admission, he was also diagnosed with fatty liver and osteoporosis. During his physical examination, his height was measured at 180 cm (1.20 SDS compared to chronological age) with unclosed osteoepiphysis, with a weight of 79.7 kg (birth weight 4.0 kg). He has no beard or armpit hair, and his penis is 5 cm long with a small testicular volume of 1 cm<sup>3</sup> for both testes. He is of normal intelligence, and no midline abnormality was observed.

On MRI scanning, a thin pituitary gland together with ectopic neurohypophysis and an absent pituitary stalk were observed. In laboratory examinations, multiple hormone deficiencies were observed: FT4 4.7pmol/L n.v. (10.42-24.32), TSH 7.67mU/L n.v. (0.35-5.50), T<0.02nmol/L n.v. (8.4-28.7), ACTH (8am) 11pmol/L n.v. (0-10.12), F(8am) 48.9nmol/L n.v. (198.7-797.5). His GH level was less than 0.05 ng/dl n.v. (0.06-5.0) with a low IGF1 level of less than 25 ng/ml, n.v. (117-252). He failed to response to GnRH stimulation test (both basal LH and stimulated LH levels were less than 0.07 mIU/ml).

Tab.	1.	Mutation	list of cases	
	••	matution	inst of cuscs	

Chromosome	Position	Position Gene Nucleotide		Amino Acid Change
1	145297661	NBPF10	c.536C>A	p.A179D
3	195510636	MUC4	c.7815G>T	p.Q2605H
3	195514903	MUC4	c.3548C>T	p.T1183M
3	195515052	MUC4	c.3399C>G	p.H1133Q

Chrom	Pos	Coverage	Mutation Call:Relative To CDS	Gene	CDS	Amino Acid Change	Mutation Call:Relative To CDS	Amino Acid Change
1	145297661	1142	c.536C>AC	NBPF10	4	p.A179DA	c.536C>A	p.A179D
3	195510636	124	c.7815G>GT	MUC4	2	p.Q2605HQ	c.7815G>T	p.Q2605H
3	195514903	201	c.3548C>CT	MUC4	2	p.T1183MT	c.3548C>T	p.T1183M
3	195515052	156	c.3399C>CG	MUC4	2	p.H1133QH	c.3399C>G	p.H1133Q

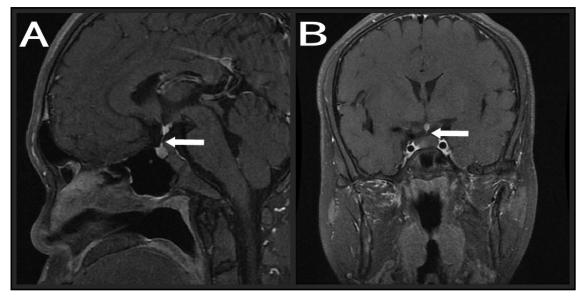

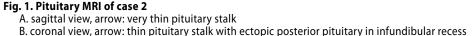

After this admission, he was given prednisolone acetate 7.5 mg per day (5 mg in the morning, 2.5 mg at afternoon), euthyrox of 50 ug per day, calcium carbonate 600 mg per day, along with injection of testosterone undecanoate at 2000U for every 3 weeks.

#### Case 2

An 18-year-old man was admitted to our department for absence of puberty. He sought for treatment for the same ailment when he was 15 years old, and was given traditional Chinese medicine. No GH was used during his life. He denied family history of this disease.

This man has hyposmia and a normal intelligence. He is now 171 cm tall (-0.28SDS compared to chronological age). His weight is 71.8 kg and his bone age is nearly 12 years old. His has a penile length of 3 cm and a testicular volume of approximately 1.5 cm<sup>3</sup> for both testes. He has very little beard and pubic hair. No midline abnormality is observed either.

On MRI scanning, a very thin pituitary stalk along with an ectopic posterior lobe was observed (Figure 1). His hormonal status is listed as below: FT4 18.36pmol/L n.v. (10.42-24.32), TSH 4.25mU/L n.v. (0.35-5.50), T 0.82nmol/L n.v. (8.4-28.7), ACTH (8am) 12.2pmol/L n.v. (0-10.12), F(8am) 335.7nmol/L n.v. (198.7-797.5). His GH was 0.15 ng/dl (normal range 0.06-5.0) with an IGF1 level of 301 ng/ml (normal range 117-252). For GnRH stimulation test, though his basal LH is less than 0.07 mIU/ml, his stimulated LH after 30min is 5.48 mIU/ml.

After this admission, he was given injection of human chorionic gonadotropin at 2000U for every 2 weeks.

## Sequencing analysis

Whole exome sequencing was applied to these two cases. The paired reads of every case were aligned to Grch37.3 Human Genome and SNPs, Indels were called by NextGENe 4.1.2 (SoftGenetics, LLC. State College, PA. http://www.softgenetics.com). Variants that were only found in these two cases were discovered. Only the coding and nonsynonymous variations that were present on one percent or lesser frequency in the East Asian and Han Chinese of 1000 Genomes and in East Asian of ExAC are selected for study. And the variations which were predicted as benign by Polyphen2 or set as benign and Likely benign of clinical significance on ClinVar submissions were filtered. Analyses were performed by NextGENe 4.1.2.

Four mutations in two genes were found, three in *MUC4* (c.7815G>T, c.3548C>T, c.3399C>G) and one in *NBPF10* (c.536C>A), details of the mutations are listed in Table 1. Variant in *NBPF10* is displayed in Figure 2.

## DISCUSSION

Here we present two unrelated PSIS cases with normal height and had never used GH. Both of these cases have deficiency for GH and gonadal hormone. Their bone age is delayed and they have little male indicators. After reviewing their growth history, we found it interesting that they seemed to have lagging catch-up growth similar to a constitutional delay of growth (One have height gain of 30 cm after age 25, the other had grown up to 171cm at age 18).

PSIS is a congenital defect, with the development of imaging technologies, it is gradually discovered and found to cause a small number of hypopituitarism cases. Currently, treatment for the disease is hormone

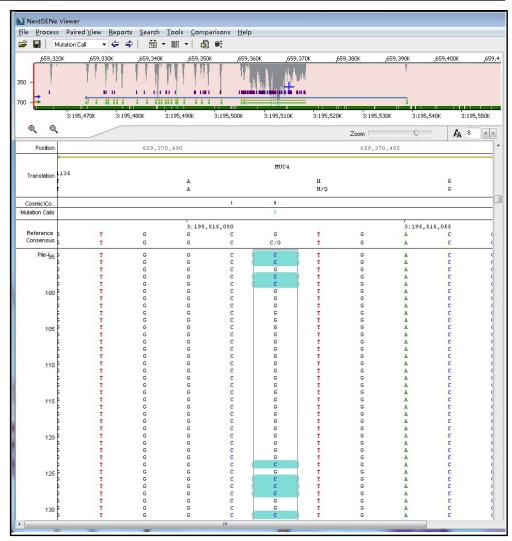

Fig. 2. Mutation in NBPF10

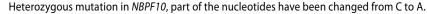

replacement therapy. As GH deficiency is commonly seen in PSIS cases, GH therapy was given to those who had growth retardation. Very few studies of PSIS treatments have been done, and evaluation of GH therapy is limited to early treatment in children (Wang et al. 2016; Tauber et al. 1997; Chehadeh et al. 2010; Coutant et al. 2001). In our center, as we accumulated PSIS cases for years, and for cases of Han Chinese are often diagnosed at elder age than foreign studies, we are able to get physical information of adult patients. We gradually found that although the PSIS patients in our center have similar features on MRI, their response to GH therapy is so different: Some people are still short after GH treatment, and some can achieve decent final height in adulthood. Because of the uncertain curative effect, many patients in China refused to accept GH therapy besides of the high expense of the treatment. Therefore we have the chance to follow up the untreated PSIS patients, particularly we found 2 male patients without GH medication who were short stature in childhood but have normal height now. We then made whole exome sequencing and association analyses to these 2 cases. After data filtering, we got 4 mutations in 2 genes, one is *MUC4*, and the other one is *NBPF10*.

NBPF (neuroblastoma breakpoint family member) family consists of dozens of recently duplicated genes primarily located in segmental duplications on human chromosome 1. It has been implicated a number of developmental and neurogenetic diseases are associated to the gene family, such as microcephaly, macrocephaly, autism, schizophrenia, mental retardation, congenital heart disease, neuroblastoma, and congenital kidney and urinary tract anomalies (Vandepoele et al. 2005). *MUC4* is generally related with cancer and plays a role in cell migration. The mutations found in these two cases may be associated with their manifestations. As concerns have been focused on a series of genetic mutations of PSIS these years (Kim et al. 2003; Cruz et al. 2010; Reynaud et al. 2011; Reynaud et al. 2012; Reynaud et al. 2005), researchers; plunged into related studies. This has raised a new question: whether the growth of these "unique" patients could be predicted

by genetic mutations and when and how to give them sexual hormone supplements to make them masculine. If some of the patients could grow by themselves to get a decent height, much cost would be saved.

And there may be other compromising factors that contributed to PSIS patients' height when GH deficiency was determined. To start with, both of these 2 patients had received traditional Chinese medicine, of which the composition is very complicated. Unlike Western medicine, the system of traditional Chinese medicine is individualized and therapy cannot be replicated, thus it lacks criteria for its efficacy. Secondly, it is commonly known that sex hormones like estrogen and androgen can stimulate growth and promote epiphyseal fusion (Simm *et al.* 2008; Shim 2015; Weise *et al.* 2001). When bone epiphysis was not completely closed, partly because of lack of sex hormones, the extremely low levels of GH and other hormones like insulin, thyroid hormone could have still contributed to growth.

Case 1 have been diagnosed fatty liver and osteoporosis, these symptoms may be attributed to the hypothyroidism caused by PSIS and the side effects of prednisone. As PSIS is a syndrome that may cause multiple hormone deficiencies, we should check the whole hormonal status of the patients in time and avoid side effects as much as possible. So comprehensive recognition of rare hypopituitarism should be enhanced in the future, especially in developing countries.

## CONCLUSIONS

The present cases suggest there were exceptions for GH deficiency patients who could gain a normal height without GH therapy. Multiple reasons have contributed to the unique phenomenon, genetic screening can be a predictor for prognoses of rare types of hypopituitarism.

## DECLARATIONS

### Ethics and consent to participate statement

This study was approved by the Ethics Committee of Chinese PLA General Hospital, China. Written informed consent was obtained from the patient for publication of this Case report. A copy of the written consent is available for review by the Editor of this journal.

### Consent to publish statements

Consent for publication of the data was obtained from the patient.

### Availability of data and materials statement

All the data supporting the findings in this study are presented in this article.

#### Competing interest

The authors declare that they have no competing interests.

## ACKNOWLEDGEMENTS

The authors thank all the participants in our study for their cooperation. This work is supported by grants from: 1) National Natural Science Foundation of China (Grant number: 81570705); 2) Key Research and Development Project of Hainan Province (Grant number: ZDYF2018117); 3) Sanya Science and Technology Innovation Project (Grant number:2017YW16); 4) Hainan Provincial Health and Family Planning Commission Project (Grant number:15A200071); 5) Yat-Sen Sailing Youth Fund (Grant number: YXQH201916); 6) Sun Yat-Sen Clinical Research Cultivating Program (Grant number: SYS-Q-202001).

## **AUTHORS' CONTRIBUTIONS**

CZW collected the data and wrote the manuscript. QHG and YMM designed the study. QW made the figures. LLG, HYL and XS collected the data. All authors have read and approved the final manuscript. QHG and YMM are corresponding authors.

#### REFERENCES

- 1 Bar C, Zadro C, Diene G, Oliver I, Pienkowski C, Jouret B, et al. Pituitary Stalk Interruption Syndrome from Infancy to Adulthood: Clinical, Hormonal, and Radiological Assessment According to the Initial Presentation. PLoS One 2015; **10**: e0142354
- 2 Coutant R, Rouleau S, Despert F, Magontier N, Loisel D, Limal JM. Growth and adult height in GH-treated children with nonacquired GH deficiency and idiopathic short stature: the influence of pituitary magnetic resonance imaging findings. J Clin Endocrinol Metab 2001; 86: 4649–54
- 3 Cruz JB, Nunes VS, Clara SA, Perone D, Kopp P, Nogueira CR. Molecular analysis of the PROP1 and HESX1 genes in patients with septo-optic dysplasia and/or pituitary hormone deficiency. Arq Bras Endocrinol Metabol 2010; **54**: 482–7
- 4 El Chehadeh S, Bensignor C, de Monleon JV, Mejean N, Huet F. The pituitary stalk interruption syndrome: endocrine features and benefits of growth hormone therapy. Ann Endocrinol (Paris) 2010; 71: 102–10
- 5 Fernandez-Rodriguez E, Quinteiro C, Barreiro J, Marazuela M, Pereiro I, Peino R, et al. Pituitary stalk dysgenesis-induced hypopituitarism in adult patients: prevalence, evolution of hormone dysfunction and genetic analysis. Neuroendocrinology 2011; 93: 181–8
- 6 Fujisawa I, Asato R, Nishimura K, Togashi K, Itoh K, Nakano Y, et al. Anterior and posterior lobes of the pituitary gland: assessment by 1.5 T MR imaging. J Comput Assist Tomogr 1987; **11**: 214–20
- 7 Fujisawa I, Kikuchi K, Nishimura K, Togashi K, Itoh K, Noma S, et al. Transection of the pituitary stalk: development of an ectopic posterior lobe assessed with MR imaging. Radiology 1987; **165**: 487–9
- 8 Kikuchi K, Fujisawa I, Momoi T, Yamanaka C, Kaji M, Nakano Y, et al. Hypothalamic-pituitary function in growth hormone-deficient patients with pituitary stalk transection. J Clin Endocrinol Metab 1988; **67**: 817–23

- 9 Kim S-S, Kim Y, Shin Y-L, Kim G-H, Kim T-U, Yoo H-W. Clinical Characteristics and Molecular Analysis of PIT1, PROP1,LHX3, and HESX1in Combined Pituitary Hormone Deficiency Patients with Abnormal Pituitary MR Imaging. Hormone Research 2003; **60**: 277–83
- 10 Reynaud R, Albarel F, Saveanu A, Kaffel N, Castinetti F, Lecomte P, et al. Pituitary stalk interruption syndrome in 83 patients: novel HESX1 mutation and severe hormonal prognosis in malformative forms. Eur J Endocrinol 2011; **164**: 457–6
- 11 Reynaud R, Barlier A, Vallette-Kasic S, Saveanu A, Guillet MP, Simonin G, et al. An uncommon phenotype with familial central hypogonadism caused by a novel PROP1 gene mutant truncated in the transactivation domain. J Clin Endocrinol Metab 2005; **90**: 4880–7
- 12 Reynaud R, Jayakody SA, Monnier C, Saveanu A, Bouligand J, Guedj AM, et al. PROKR2 variants in multiple hypopituitarism with pituitary stalk interruption. J Clin Endocrinol Metab 2012; 97: E1068–73
- 13 Shim KS. Pubertal growth and epiphyseal fusion. Ann Pediatr Endocrinol Metab 2015; **20**: 8–12
- 14 Simm PJ, Bajpai A, Russo VC, Werther GA. Estrogens and growth. Pediatr Endocrinol Rev 2008; 6: 32–41

- 15 Tauber M, Moulin P, Pienkowski C, Jouret B, Rochiccioli P. Growth hormone (GH) retesting and auxological data in 131 GH-deficient patients after completion of treatment. J Clin Endocrinol Metab 1997; 82: 352–6
- 16 Vandepoele K, Van Roy N, Staes K, Speleman F, van Roy F. A novel gene family NBPF: intricate structure generated by gene duplications during primate evolution. Mol Biol Evol 2005; 22: 2265–74
- 17 Yang Y, Guo QH, Wang BA, Dou JT, Lv ZH, Ba JM, et al. Pituitary stalk interruption syndrome in 58 Chinese patients: clinical features and genetic analysis. Clin Endocrinol (Oxf) 2013; 79: 86–92
- 18 Wang CZ, Guo LL, Han BY, Wang AP, Liu HY, Su X, et al. Growth Hormone Therapy Benefits Pituitary Stalk Interruption Syndrome Patients with Short Stature: A Retrospective Study of 75 Han Chinese. Int J Endocrinol 2016; 2016: 1896285
- 19 Wang W, Wang S, Jiang Y, Yan F, Su T, Zhou W, et al. Relationship between pituitary stalk (PS) visibility and the severity of hormone deficiencies: PS interruption syndrome revisited. Clin Endocrinol (Oxf) 2015; 83: 369–76
- 20 Weise M, De-Levi S, Barnes KM, Gafni RI, Abad V, Baron J. Effects of estrogen on growth plate senescence and epiphyseal fusion. Proc Natl Acad Sci U S A 2001; 98: 6871–6