# Long lasting complex nocturnal hallucinations during Osmotic Release Oral System (OROS) methylphenidate treatment in a 7-year old girl

### Michal GOETZ<sup>1</sup>, Iva Příhodová<sup>2</sup>, Michal Hrdlička<sup>1</sup>

Department of Child and Adolescent Psychiatry, 2<sup>nd</sup> Faculty of Medicine, University Hospital Motol, Charles University in Prague, Czech Republic

2 Department of Neurology, 1<sup>st</sup> Faculty of Medicine, General Teaching Hospital Prague, Charles University in Prague, Czech Republic

Correspondence to:	Michal Goetz, MD.
	Department of Child and Adolescent Psychiatry
	Charles University in Prague, 2 <sup>nd</sup> Faculty of Medicine, University Hospital Motol,
	V Uvalu 84, Prague 5, 15006, Czech Republic.
	теl: +420728718595; FAX: +420224433420 ; E-MAIL: michal.goetz@lfmotol.cuni.cz

Submitted: 2011-07-23 Accepted: 2011-08-27 Published online: 2011-11-12

# *Key words:* ADHD; methyplhenidate; Osmotic Release Oral System (OROS); sleep; confussional arousals; hallucinations; children; side effects

Neuroendocrinol Lett 2011; 32(5):619-622 PMID: 22167138 NEL320511C04 © 2011 Neuroendocrinology Letters • www.nel.edu

Abstract We report a case of a girl with Attention deficit hyperactivity disorder (ADHD) and Oppositional defiant disorder (ODD) who experienced a 3-hour episode of nocturnal complex bizarre visual hallucinations when treated with 18 mg Osmotic Release Oral System (OROS) methylphenidate (MPH). Nocturnal polysom-nography performed two weeks later revealed REM sleep reduction (17%) and fragmentation. Two episodes of confusional arousals were recorded. This finding is typical of parasomnia associated with NREM sleep – disorder of arousal. We hypothesize that this preexisting sleep impairment represents a factor of vulner-ability to MPH sleep side effects. In our search of literature, we found no report of nocturnal hallucination alone during treatment with stimulants.

#### Abbreviations:

ADHD ODD OROS MPH IR REM NREM	<ul> <li>Attention deficit hyperactivity disorder</li> <li>Oppositional defiant disorder</li> <li>Osmotic Release Oral System</li> <li>Methylphenidate</li> <li>Immediate Release</li> <li>Rapid eye movement</li> <li>Non Rapid eye movement</li> </ul>

#### INTRODUCTION

The use of stimulants increased by several hundred percent during last two decades (Bohkari *et al.* 2005). They are prescribed to a wider age spectrum of patients (increased use in preschoolers and adults) (Vitiello *et al.* 2007, Biederman *et al.* 2010). This may confront clinicians with rare but serious adverse effects more often, and emphasize safety issues (Mosholder *et al.* 2009, Ptacek *et al.* 2009). We report the case of a girl with Attention deficit hyperactivity disorder (ADHD) and Oppositional defiant disorder (ODD) who experienced a 3-hour episode of nocturnal complex visual hallucinations in response to treatment with18 mg Osmotic Release Oral System (OROS) methylphenidate (MPH). Visual and somatic hallucinations have been described in association with MPH given in terapeutical doses (Gross-Tsur *et al.* 2004; Rashid & Mitelman 2007; Halevy and Shuper 2009) or in combination (Coskun & Zoroglu 2008). Our literature search revealed no report of nocturnal only hallucination during treatment with stimulants.

## CASE

The patient is a 7-year old girl with DSM-IV ADHD Combined subtype and ODD diagnosed when she was 6. Her family consulted a child psychiatrist because of the girl's maladaptation at school. At diagnosis, the Child Symptom Inventory score (CSI-4) ADHD subscore was 33 as rated by her mother, and 14 relative to ODD).

She had a positive perinatal history (mild perinatal asphyxia), normal psychomotor development, and daily enuresis till the age of 5. Neuropsychological assessment before entering school at 6 years of age found impaired fine motor coordination, high distractibility, hyperactivity and oppositional behavior. There was no evidence of autism or mental retardation. She had no history of psychotic symptoms. Neurological examination was normal, EEG revealed no abnormalities even after hyperventilation and photostimulation. Chronic sleep problems were reported – fear of darkness, restless sleep, repeated nighttime awakenings, inconsolable crying during the night. No excessive daytime sleepiness was recorded. Treatment with Immediate-Release (IR) MPH was initiated with the dosage gradually titrated up to 10 mg in two doses. Immediate-release MPH was switched to 18 mg Osmotic Release Oral System (OROS) MPH after three weeks. The girl's mother reported significant improvement in her daughter's behavior, in particular fewer conflicts and longer involvement in one activity, with mild abdominal pain and decreased appetite as the side effects.

After 2.5 months of treatment with 18 mg OROS-MPH, the girl experienced a 3-hour episode of complex nocturnal visual hallucinations. She came to her parent's bedroom at 3 a.m. crying because she was scared by crocodiles which she claimed she saw in the house. The girl appeared to be fully awake, standing in the corner of the room, anxious and shaking. The mother tried to calm her down verbally, but the girl was afraid that the crocodiles could harm her mother so she told her not to approach. This went on for about three hours and then slowly disappeared. The girl remembered well what had happened during the night and was found unusually silent and inhibited the day after. The family consulted a psychiatrist, and OROS MPH was discontinued. The girl was found in good physical health with normal neurological findings. No recurrence of

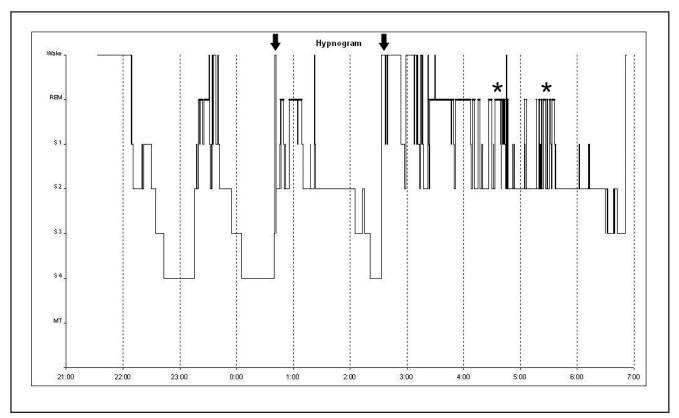

Fig. 1. Sleep examination – hypnogram. Confusional arousals from NREM sleep are marked with arrows. REM sleep fragmentation is apparent especially in the early morning hours (marked with stars).

hallucinations occurred after methylphenidate was withdrawn . Nocturnal polysomnography performed two weeks later revealed reduction (17%) and fragmentation of REM sleep, especially in the early morning hours. Two episodes of partial arousal from delta sleep were recorded connected with sitting on the bed, confusion and somniloquence (Figure 1). The second episode appeared at 2:30. The duration of the episodes was from 1 to 3 minutes. This finding was typical of parasomnia associated with NREM sleep – disorder of arousal. According to the type of behavior, the episodes were classified as confusional arousals.

After a 3-month drug-free period, treatment with atomoxetine was initiated, with no episode of psychotic symptoms or sleep impairment.

### DISCUSSION

There are several reports of daytime psychotic perception disturbances in association with methylphenidate. Vivid visual hallucinations of creatures, mosquitoes, horseflies (Young 1981), snakes, roaches, mosquitos (Gross-Tzur *et al.* 2004), bugs (Rashid & Mitelman 2007) and most recently – rats – as reported by Halevy and Shuper (2009) in the case of a 15-year-old boy. The interval between the start pf MPH treatment and the onset of hallucination varies from days to years. Gross-Tzur *et al.* (2004) suggest stimulation of the sensory areas in the central nervous system as an underlying mechanism.

Sleep-related hallucinations represent a special type of parasomnia involving hypnagogic and hypnopompic hallucinations but also complex nocturnal hallucination as a distinct form (American Academy of Sleep Medicine 2005).

Complex nocturnal hallucinations typically occur following a sudden awakening, without a recall of the preceding dream. They usually take the form of complex, vivid, relatively motionless, images of people or animals, sometimes distorted in shape or size (Silber et al. 2005). Though wide awake, the patients often initially perceive the hallucinations as real and frightening. The hallucinations may persist for minutes and usually disappear if ambient illumination is increased. The pathophysiology is not clear and diverse etiology is discussed (Silber et al. 2005). Predisposing and precitipating factors are neurologic and visual disorders (narcolepsy, visual loss, midbrain and diencephalic pathology), use of beta adrenergic receptor blocking medication, anxiety and mood disorder, sleep-onset insomnia and previous insufficient sleep (American Academy of Sleep Medicine 2005). Complex nocturnal hallucinations are rare and, unlike other types of sleep hallucinations, reported to arise from NREM sleep. Association with disorder of arousal and complex nocturnal hallucinations has already been described in two patients (Kavey 1993).

The study Comparison of Methylphenidates in the Analog Classroom Setting (COMACS) found appe-

tite and sleep problems, most commonly exacerbated by long acting MPH (Sonuga-Barke et al. 2009). On the other hand, Kim et al. (2010) did not find OROS-MPH as sleep affecting, but they had excluded children with ADHD and sleep disorders. This hardly represents a regular clinical sample. Children with ADHD are significantly more impaired than the controls in the subjective and objective sleep measures (Cortese et al. 2009). Although the clinical effects of OROS-MPH usually disappear within12 hours, residual levels of MPH may remain in the evening and at bedtime (Sonuga-Barke et al. 2009). Methylphenidate has relatively slow clearance from the brain, and the duration of the side effects parallels the temporal course of MPH in the brain (Volkow et al. 2003). Besides, the individual variability in response to MPH appears to be due to the differences in the responsivity of the dopamine and/or norepinephrine systems (Volkow et al. 1996; Paclt et al. 2010). In order to identify any preexisting sleep impairment as a potential risk factor we performed nocturnal polysomnography two weeks after the episode of hallucinations. In our patient parasomnia associated with NREM sleep - disorder of arousal was apparent (Figure 1). We hypothesize that this represents a factor of vulnerability to MPH sleep side effects.

While nocturnal hallucinations usually last only minutes (Silber et al. 2005), in our patient they persisted for 3 hours, and, despite the mother's attempts, the girl was unable to grasp reality and remained scared for all the time of the episode. She was repordetly anxious and behaviorally inhibited for all of the next day. This suggests considerable impact on the child's mental health with the risk of posttraumatic stress disorder. Patients with complex nocturnal hallucinations may jump out of the bed in terror, act upon the influence of images, and injure themselves. As this type of parasomnia is potentially dangerous for the patient and family members, careful sleep history should be taken before treatment and reevaluated in the course of therapy, especially when the dose is increased, or switched to long acting formulas.

#### ACKNOWLEDGEMENTS

Supported by Charles University Grant GAUK 383/2010

#### REFERENCES

- 1 American Academy of Sleep Medicine (2005). The International Classification of Sleep Disorders. Diagnostic and Coding manual, 2<sup>nd</sup> ed. Westchester, IL.
- 2 Biederman J, Mick E, Surman C, Doyle R, Hammerness P, Kotarski M, et al (2010). A randomized, 3-phase, 34-week, double-blind, long-term efficacy study of osmotic-release oral systemmethylphenidate in adults with attention-deficit/hyperactivity disorder. J Clin Psychopharmacol. **30:** 549–553.

- 3 Bokhari F, Mayes R, Scheffler RM (2005). An analysis of the significant variation in psychostimulant use across the U. S. Pharmacoepidemiol Drug Saf. 14: 267–275.
- 4 Cortese S, Faraone SV, Konofal E, Lecendreux M (2009). Sleep in children with attention-deficit/hyperactivity disorder: metaanalysis of subjective and objective studies. J Am Acad Child Adolesc Psychiatry. 48: 894–908.
- 5 Coskun M, Zoroglu S (2008). Tactile and visual hallucinations in a child with methylphenidate and fluoxetine combination. J Clin Psychopharmacol. 28: 723–725.
- 6 Gross-Tsur V, Joseph A, Shalev RS (2004). Hallucinations during methylphenidate therapy. Neurology. 63: 753–754.
- 7 Halevy AQ, Shuper A (2009). Methylphenidate induction of complex visual hallucination. J Child Neurol. **24:** 1005–1007.
- 8 Kavey NB, Whyte J (1993). Somnambulism associated with hallucinations. Psychosomatics. 34: 86–89.
- 9 Kim HW, Yoon IY, Cho SC, Kim BN, Chung S, Lee H, et al (2010). The effect of OROS methylphenidate on the sleep of children with attention-deficit/hyperactivity disorder. Int Clin Psychopharmacol. 25: 107–115.
- 10 Mosholder AD, Gelperin K, Hammad TA, Phelan K, Johann-Liang R (2009). Hallucinations and other psychotic symptoms associated with the use of attention-deficit/hyperactivity disorder drugs in children. Pediatrics. **123:** 611–616.
- 11 Paclt I, Drtilkova I, Kopeckova M, Theiner P, Serý O, Cermakova N (2010). The association between Taql A polymorphism of ANKK1 (DRD2) gene and ADHD in the Czech boys aged between 6 and 13 years. Neuro Endocrinol Lett. **31:** 131–136.

- 12 Ptacek R, Kuzelova H, Paclt I, Zukov I, Fischer S (2009). Anthropometric changes in non-medicated ADHD boys. Neuro Endocrinol Lett. **30**: 377–381.
- 13 Rashid J, Mitelman S (2007). Methylphenidate and somatic hallucinations. J Am Acad Child Adolesc Psychiatry. **46:** 945–946.
- 14 Silber MH, Hansen MR, Girish M (2005). Complex nocturnal visual hallucinations. Sleep Med. **6:** 363–366.
- 15 Sonuga-Barke EJ, Coghill D, Wigal T, DeBacker M, Swanson J (2009). Adverse reactions to methylphenidate treatment for attention-deficit/hyperactivity disorder: structure and associations with clinical characteristics and symptom control. J Child Adolesc Psychopharmacol. **19:** 683–690.
- 16 Vitiello B, Abikoff HB, Chuang SZ, Kollins SH, McCracken JT, Riddle MA, *et al* (2007). Effectiveness of methylphenidate in the 10-month continuation phase of the Preschoolers with Attention-Deficit/Hyperactivity Disorder Treatment Study (PATS). J Child Adolesc Psychopharmacol. **17:** 593–604.
- 17 Volkow ND, Swanson JM (2003). Variables that affect the clinical use and abuse of methylphenidate in the treatment of ADHD. Am J Psychiatry. **160:** 1909–1918.
- 18 Volkow ND, Wang GJ, Gatley SJ, Fowler JS, Ding YS, Logan J, *et al* (1996). Temporal relationships between the pharmacokinetics of methylphenidate in the human brain and its behavioral and cardiovascular effects. Psychopharmacology (Berl). **123**: 26–33.
- 19 Young JG (1981). Methylphenidate-induced hallucinosis: case histories and possible mechanisms of action. J Dev Behav Pediatr. **2:** 35–38.